

A rare case of centronuclear myopathy with *DNM2* mutation: genotype–phenotype correlation

Amir Ghorbani Aghbolaghi^a, Mirna Lechpammer^a

How to cite: Ghorbani Aghbolaghi A, Lechpammer M. A rare case of centronuclear myopathy with *DNM2* mutation: genotype–phenotype correlation. *Autops Case Rep* [Internet]. 2017;7(2):43-48. <http://dx.doi.org/10.4322/acr.2017.020>

ABSTRACT

Centronuclear myopathy (CNM) is a group of rare genetic muscle disorders characterized by muscle fibers with centrally located nuclei. The most common forms of CNM have been attributed to X-linked recessive mutations in the *MTM1* gene; autosomal-dominant mutations in the *DNM2* gene-encoding dynamin-2, the *BIN1* gene; and autosomal-recessive mutations in *BIN1*, *RYR1*, and *TTN* genes. Dominant CNM due to *DNM2* mutations usually follows a mild clinical course with the onset in adolescence. Currently, around 35 mutations of the *DNM2* gene have been identified in CNM; however, the underlying molecular mechanism of *DNM2* mutation in the pathology of CNM remains elusive, and the standard clinical characteristics have not yet been defined. Here, we describe the case of a 17-year-old female who presented with proximal muscle weakness along with congenital anomalous pulmonary venous connection (which has not been described in previous cases of CNM), scoliosis, and lung disease without a significant family history. Her creatine kinase level was normal. Histology, special stains, and electron microscope findings on her skeletal muscle biopsy showed CNM with the characteristic features of a *DNM2* mutation, which was later confirmed by next-generation sequencing. This case expands the known clinical and pathological findings of CNM with *DNM2* gene mutation.

Keywords

Centronuclear; Myopathy; *DNM2*; Congenital

INTRODUCTION

Centronuclear myopathy (CNM) is a rare congenital myopathy, which was first described as myotubular myopathy by Spiro et al.¹ in 1966. The muscle biopsy is characterized by myofibers with centrally placed nucleoli, which are reminiscent of the myotube stage of muscle development. The authors suggested that it originated from an arrested maturation of embryonic muscle. Hence, the condition was called myotubular myopathy. It remains unclear if muscle development was arrested; therefore the term “centronuclear myopathies” was preferred, especially for the late

onset forms. The term “myotubular” is now used to denote severe infantile cases, and reserve CNM denotes clinically milder cases affecting older patients in whom the muscle biopsy tends to appear “more mature.”²⁻⁴

CNM is usually caused by a mutation in the myotubularin (*MTM1*), amphiphysin 2 (*BIN1*), and dynamin 2 (*DNM2*) genes, which are involved in membrane remodeling and trafficking, suggesting a common CNM pathophysiology.⁵ In addition to CNM, dissimilar *DNM2* mutations are associated with Charcot–Marie–Tooth (CMT) peripheral neuropathy

^a University of California, Davis Medical Center, Department of Pathology and Laboratory Medicine. Sacramento, CA, USA.



(CMTD1B and CMT2M), indicating a tissue-specific impact of the mutations. Defects in membrane trafficking due to *DNM2* mutations potentially represent a common pathological mechanism in CNM and CMT.⁶

Three main forms of CNM are recognized according to the mode of inheritance and clinical presentation⁷ (Table 1):

1. **X-linked myotubular myopathy (XLMTM):** This form of CNM is the most severe and the most commonly diagnosed type, which is caused by a mutation in the *MTM1* gene located at Xq27-q28.^{4,8} Almost all cases occur in males and present with severe hypotonia, which frequently causes respiratory failure at birth. Facial weakness, ptosis, and extraocular muscle weakness are common. Rarely, abnormal genital development occurs.⁹ Heterozygous female carriers may present with limb girdle and facial weakness.¹⁰ Mutations in *MTM1* have also been recognized as the underlying cause of atypical forms of XLMTM in newborn boys, female infants, and adult men and women, which presents a histological alteration in some muscle fibers that resemble a necklace (“necklace fibers”).¹¹ Muscle biopsies from XLMTM patients show numerous fibers with central nuclei resembling myotubes, which are frequently surrounded by a paler peripheral halo. These perinuclear paler halos are due to mitochondria aggregates, glycogen granules, and a reduction in myofilaments.^{12,13}

2. **Autosomal recessive CNM (ARCNM):** This form presents with relatively mild weakness that may be unrecognized in the neonatal period. It is caused by mutations in the bridging integrator 1 gene (*BIN1*).^{14,15} Mutations in the *RYR1* gene have also been described in patients with congenital myopathy with central nuclei, although it is now recognized that these patients have a form of *RYR1*-related congenital myopathy rather than CNM.^{16,17} Recessive mutations in *TTN* that encode the giant sarcomeric ruler protein, titin, have also been identified in some patients with congenital myopathies with central nuclei.¹⁸ The muscle biopsies in *BIN1*-related CNM show a large majority of rounded fibers with centralized nuclei and an increased amount of endomysial fibrosis; some fibers have clusters of centrally placed nuclei on H&E staining. The presence or absence of ophthalmoparesis in early onset cases has been suggested as a means to clinically classify ARCNM into three subgroups:¹⁹ (i) early onset with ophthalmoparesis: patients tend to be more severely affected and may present with dysmorphic features; (ii) early onset without ophthalmoparesis; and (iii) late onset without ophthalmoparesis: affected patients have a clinical phenotype similar to patients with autosomal dominant CNM.

3. **Autosomal dominant CNM (ADCNM):** This disorder not only involves mainly limb girdle, trunk, and neck muscles, but also it may affect the distal muscles. Weakness may not become evident until the third decade of life. It is caused by a mutation in dynamin 2 (*DNM2*) on chromosome 19.²⁰ The most prominent histopathological features include the frequency of centrally located nuclei

Table 1. Centronuclear myopathies

Centronuclear myopathy	Mutation	Clinical presentation	Microscopic features
XLMTM	<i>MTM1</i> gene (Xq28)	Usually males, hypotonia, respiratory failure at birth, facial weakness, ptosis, and extraocular muscle weakness	Fibers with central nuclei resembling myotubes, which are frequently surrounded by a paler peripheral halo
		Heterozygous female carriers may present with limb girdle and facial weakness	Some muscle fibers that resemble a “necklace”
ARCNM	<i>BIN1</i> gene (2q14.3) <i>RYR1</i> gene (19q13.2) <i>TTN</i> gene (2q31.2)	Early onset with ophthalmoparesis: tend to be more severely affected and may present with dysmorphic features	Large majority of rounded fibers with centralized nuclei and an increase of endomysial fibrosis; some fibers have clusters of centrally placed nuclei
		Early onset without ophthalmoparesis	
		Late onset without ophthalmoparesis: (similar to ADCNM)	
ADCNM	<i>DNM2</i> gene (19p13.2)	Classic form: it is characterized by late onset (may present in the patient's 30s) and slow progression With muscle hypertrophy: it presents at a younger age with a more rapid course	Numerous fibers with centrally located nuclei and sarcoplasmic strands radiating from the central nucleus (“spoke-like appearance”), hypotrophy of type 1 fibers

ADCNM = autosomal dominant centronuclear myopathy; ARCNM = autosomal recessive centronuclear myopathy; XLMTM = X-linked myotubular myopathy.

in a large number of the extrafusal muscle fibers, the radial arrangement of sarcoplasmic strands around the central nuclei, and the predominance and hypotrophy of type 1 fibers. ADCNM can be divided to two subgroups due to the presence or absence of muscle hypertrophy:¹⁹ (i) classic form: this is characterized by late onset and slow progression; and (ii) with muscle hypertrophy: this usually presents at a younger age and has a more rapid course.

CASE REPORT

A 17-year-old Caucasian female with a past medical history of anomalous pulmonary venous connection (left to right shunt), biphasic thoracolumbar scoliosis, and restrictive lung disease, presented with progressive proximal muscle weakness and lumbar pain. There was no specific family history of neurological disease. Upon physical examination, we observed levoscoliosis and weakness in the bilateral upper extremities (4/5) and the lower extremities (3/5). She was unable to walk on her toes or heels, and was unable to arise from a squatting position, although her gait was not grossly abnormal on observation. There was no facial weakness, and her extraocular

movements were intact. Sensory examination showed intact sensation bilaterally. There was no spasticity, Babinski sign, or ankle clonus.

An x-ray showed scoliosis and kyphoscoliosis. Magnetic resonance imaging findings were suggestive of paraspinal muscle edema suspicious for an underlying myopathy process. A partial anomalous pulmonary venous return with left to right shunt was also observed. An electromyography (EMG) showed electrodiagnostic evidence of diffuse myopathic process. The creatine kinase (CK) level was normal: 68 (reference range: 0-250 U/L).

The microscopic examination of the muscle biopsy (left vastus lateralis) showed excess variability in fiber size (Figure 1A), and frequent myonuclei in the center of the muscle fibers (Figure 1B), which often formed chains when viewed longitudinally (Figure 1C). Degenerating fibers, angulated, split fibers, and nuclear bags were not present. Myophagocytosis was not present, and inflammatory infiltrates were not seen. Rare fibers contained central red stippling; however, definitive ragged red fibers were not seen. NADH histochemistry showed increased reaction in

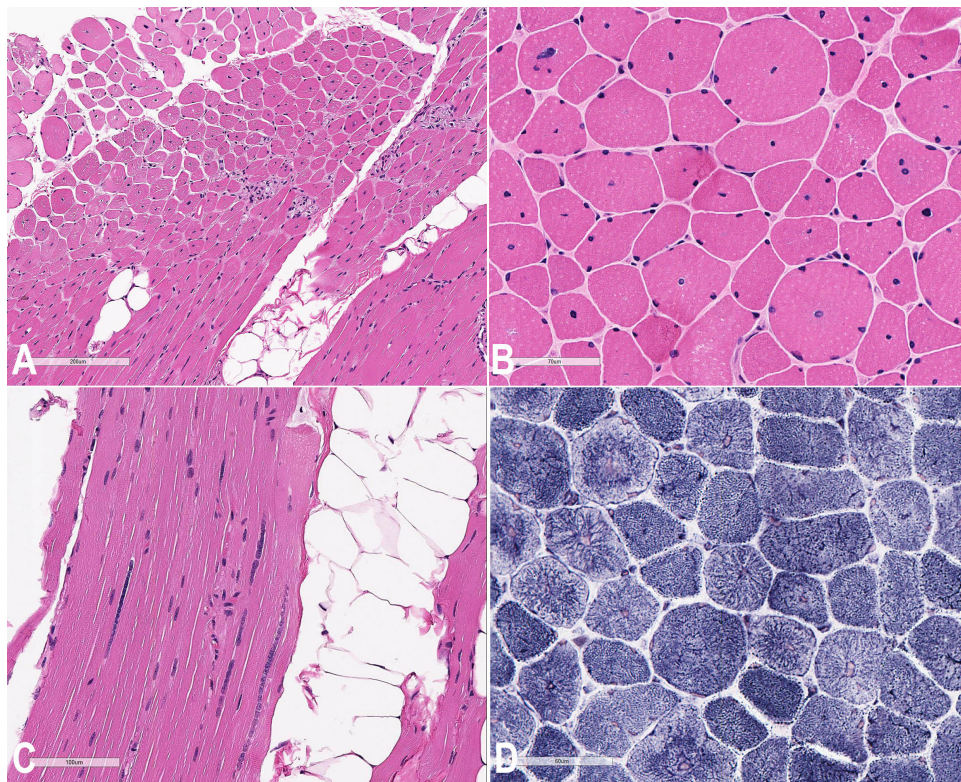

Figure 1. Photomicrography of the muscle biopsy. **A** - Fiber size variation and centralized nuclei especially in small fibers (H&E); **B** - Central nuclei are observed in majority of cells (H&E); **C** - Centrally located nuclei often forming chains in a longitudinal section (H&E); **D** - Radial arrangement of inter-myofibrillar network (spoke-like appearance) (NADH stain).

Figure 2. Photomicrography of the muscle biopsy. **A** - ATPase (pH 4.3) type II fiber hypertrophy and type I fiber predominance (>90%); **B** - Electronic microscopy: fibers with central nuclei and radial sarcoplasmic strands (X 6300).

the center of some fibers with radial arrangement of the intermyofibrillar network radiating from the central nucleus (a spoke-like appearance on the fibers) (Figure 1D).

ATPase (pH 9.8, 4.6, 4.3) histochemical stains show type I fiber predominating (more than 90%), and type II fibers were normal in size or were hypertrophic (Figure 2A). Electron microscopy with toluidine blue staining showed disruption of myofibers particularly around the central nuclei (Figure 2B). Glycogen content appeared mildly increased in areas, and scattered collections of mitochondria and occasional nonspecific inclusions were noted.

Mitochondrial DNA (mtDNA) whole genome sequencing was performed at a third-party lab (using the internal guidelines at the Medical Neurogenetic Lab, State of Georgia license #044-146) and showed a heterozygous missense variant in exon 11 of the *DNM2* gene located on chromosome 19; *DNM2* (NM_001005360.2):c.1393C>T: p.Arg465Trp. This variant corresponded to the SNP rs121909091 and had been observed previously in at least three individuals with CNM, according to the ClinVar database. It is not found in more than 60,000 controls in the ExAC database.²¹

DISCUSSION

CNM is a rare congenital myopathy, which can be diagnosed based on histology. Three forms of the disease are clinically recognized: (i) the X-linked

severe neonatal form, which is caused by *MTM1* mutation; (ii) the autosomal recessive childhood onset form, which is usually caused by *BIN1* mutation; and (iii) the autosomal dominant adult-onset form, which is caused by *DNM2* mutation. Genotype–phenotype correlation hypotheses are drawn from published and new data and allow an efficient screening strategy for molecular diagnosis. Here, we report the clinical, pathological, and molecular characteristics of a 17-year-old patient with *DNM2*-related CNM, which was confirmed by genetic testing. The patient presented with muscle weakness and associated disabilities (thoracolumbar scoliosis with restrictive lung disease), as well as anomalous pulmonary venous connection. Because the cardiac abnormality has not been described in patients with *DNM2*-related CNM, it is not clear whether it could be just a co-occurrence condition or the first description of this new finding. Therefore, more evidence is needed to conclude this matter. The laboratory work-up showed normal blood CK levels; however, the EMG study was consistent with myopathy. The microscopic and histochemistry studies of the muscle biopsy showed radial oxidative staining of sarcoplasmic strands (on NADH staining) and type I muscle fiber predominance with type II muscle fiber hypertrophy (on ATPase staining), which was suggestive of *DNM2*-related changes. A further genetic work-up revealed a *DNM2* mutation on chromosome 19, and confirmed the diagnosis of ADCNM.

REFERENCES

1. Spiro AJ, Shy GM, Gonatas NK. Myotubular myopathy: persistence of fetal muscle in an adolescent boy. *Arch Neurol*. 1966;14(1):1-14. PMID:4954227. <http://dx.doi.org/10.1001/archneur.1966.00470070005001>.
2. Fardeau M. Skeletal muscle pathology. In: Mastaglia FL, Walton Sir JN, editors. *Congenital myopathies*. London: Churchill Livingstone; 1982. p. 161-203.
3. Fardeau M, Tome F. Congenital myopathies. In: Engel AG, Franzini-Armstrong C, editors. *Myology*. 2nd ed. New York: McGraw Hill; 1994. p. 1500-25.
4. North KN. Congenital myopathies. In: Engel A, Franzini-Armstrong C, editors. *Myology*. 3rd ed. New York: McGraw Hill; 2004. p. 1473-533.
5. Toussaint A, Cowling BS, Hnia K, et al. Defects in amphiphysin 2 (*BIN1*) and triads in several forms of centronuclear myopathies. *Acta Neuropathol*. 2011;121(2):253-66. PMID:20927630. <http://dx.doi.org/10.1007/s00401-010-0754-2>.
6. Bohm J, Biancalana V, DeChene ET, et al. Mutation spectrum in the large GTPase dynamin 2, and genotype-phenotype correlation in autosomal dominant centronuclear myopathy. *Hum Mutat*. 2012;33(6):949-59. PMID:22396310. <http://dx.doi.org/10.1002/humu.22067>.
7. Zanoteli E, Oliveira AS, Schmidt B, Gabbai AA. Centronuclear myopathy: clinical aspects of ten Brazilian patients with childhood onset. *J Neurol Sci*. 1998;158(1):76-82. PMID:9667782. [http://dx.doi.org/10.1016/S0022-510X\(98\)00091-4](http://dx.doi.org/10.1016/S0022-510X(98)00091-4).
8. Laporte J, Hu LJ, Kretz C, et al. A gene mutated in X-linked myotubular myopathy defines a new putative tyrosine phosphatase family conserved in yeast. *Nat Genet*. 1996;13(2):175-82. PMID:8640223. <http://dx.doi.org/10.1038/ng0696-175>.
9. Bartsch O, Kress W, Wagner A, Seemanova E. The novel contiguous gene syndrome of myotubular myopathy (*MTM1*), male hypogonadism and deletion in Xq28: report of the first familial case. *Cytogenet Cell Genet*. 1999;85(3-4):310-4. PMID:10449925. <http://dx.doi.org/10.1159/000015284>.
10. Sutton IJ, Winer JB, Norman AN, Liechti-Gallati S, MacDonald F. Limb girdle and facial weakness in female carriers of X-linked myotubular myopathy mutations. *Neurology*. 2001;57(5):900-2. PMID:11552027. <http://dx.doi.org/10.1212/WNL.57.5.900>.
11. Bevilacqua JA, Bitoun M, Biancalana V, et al. "Necklace" fibers, a new histological marker of late-onset *MTM1*-related centronuclear myopathy. *Acta Neuropathol*. 2009;117(3):283-91. PMID:19084976. <http://dx.doi.org/10.1007/s00401-008-0472-1>.
12. Romero NB. Centronuclear myopathies: a widening concept. *Neuromuscul Disord*. 2010;20(4):223-8. PMID:20181480. <http://dx.doi.org/10.1016/j.nmd.2010.01.014>.
13. Pierson CR, Tomczak K, Agrawal P, Moghadaszadeh B, Beggs AH. X-linked myotubular and centronuclear myopathies. *J Neuropathol Exp Neurol*. 2005;64(7):555-64. PMID:16042307. <http://dx.doi.org/10.1097/01.jnen.0000171653.17213.2e>.
14. Nicot AS, Toussaint A, Tosch V, et al. Mutations in amphiphysin 2 (*BIN1*) disrupt interaction with dynamin 2 and cause autosomal recessive centronuclear myopathy. *Nat Genet*. 2007;39(9):1134-9. PMID:17676042. <http://dx.doi.org/10.1038/ng2086>.
15. Claeys KG, Maisonobe T, Böhm J, et al. Phenotype of a patient with recessive centronuclear myopathy and a novel *BIN1* mutation. *Neurology*. 2010;74(6):519-21. PMID:20142620. <http://dx.doi.org/10.1212/WNL.0b013e3181cef7f9>.
16. Jungbluth H, Zhou H, Sewry CA, et al. Centronuclear myopathy due to a de novo dominant mutation in the skeletal muscle ryanodine receptor (*RYR1*) gene. *Neuromuscul Disord*. 2007;17(4):338-45. PMID:17376685. <http://dx.doi.org/10.1016/j.nmd.2007.01.016>.
17. Bevilacqua JA, Monnier N, Bitoun M, et al. Recessive *RYR1* mutations cause unusual congenital myopathy with prominent nuclear internalisation and large areas of myofibrillar disorganisation. *Neuropathol Appl Neurobiol*. 2011;37(3):271-84. PMID:21062345. <http://dx.doi.org/10.1111/j.1365-2990.2010.01149.x>.
18. Ceyhan-Birsoy O, Agrawal PB, Hidalgo C, et al. Recessive truncating titin gene, *TTN*, mutations presenting as centronuclear myopathy. *Neurology*. 2013;81(14):1205-14. PMID:23975875. <http://dx.doi.org/10.1212/WNL.0b013e3182a6ca62>.
19. Jeannet PY, Bassez G, Eymard B, et al. Clinical and histologic findings in autosomal centronuclear myopathy. *Neurology*. 2004;62(9):1484-90. PMID:15136669. <http://dx.doi.org/10.1212/01.WNL.0000124388.67003.56>.
20. Bitoun M, Maugenre S, Jeannet P-Y, et al. Mutations in dynamin 2 cause dominant centronuclear myopathy. *Nat Genet*. 2005;37(11):1207-9. PMID:16227997. <http://dx.doi.org/10.1038/ng1657>.
21. National Center for Biotechnology Information – NCBI [cited 2016 Sept 26]. Available from: <https://www.ncbi.nlm.nih.gov/clinvar/variation/7281/>

Author contributions: Ghorbani Aghbolaghi A performed the clinical analysis of the case, gave a substantial contribution to the study design, data generation and analysis, writing of the manuscript and has approved the final version. Lechpammer M performed pathological and clinical analysis of the case, gave a substantial contribution to the study design, the data generation and analysis, the writing of the manuscript, and approved the final version.

Conflict of interest: None

Financial support: None

Submitted on: April 26th, 2017

Accepted on: May 29th, 2017

Correspondence

Amir Ghorbani Aghbolaghi

Department of Pathology and Laboratory Medicine - Davis Medical Center - University of California

4400 V Street – Sacramento/CA – USA

95817-1445

Phone: +1 (949) 6099916

dr.amir@me.com